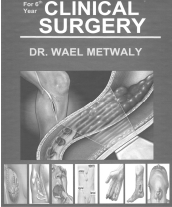


REVISION 14

INGUINO-SCROTAL

BY DR. WAEL METWALY

<p>★ Clinical</p>  <ul style="list-style-type: none"> - Undescended testis - Varicocele - Hydrocele 	<p>★ Operative</p>  <ul style="list-style-type: none"> - Undescended testis - Varicocele - Hydrocele
<p>★ Jars</p>  <ul style="list-style-type: none"> - Seminoma - Teratoma - Torsion testis - Filarial Funiculitis - T.B Epididymo-orchitis 	<p>★ X-rays</p>  <p>-----</p>

EXAMS

- A. Written Questions
- B. Explanations
- C. Cases

A. WRITTEN QUESTIONS

2003

- Discuss C/P & DD of **Torsion Testis**
- Enumerate types of **Hydrocele**

(9 Marks) دور ثانی
(10 Marks)

2004

- Discuss C/P & DD of **Torsion Testis**

(10 Marks) دور ثانی

2007

- Discuss C/P & treatment of **1ry Vaginal hydrocele**

(5 Marks)

2008

- Discuss C/P & treatment of **1ry Varicocele**

(5 Marks) دور ثانی

2009

- Adolescent boy, came to emergency room, complaining of severe pain in the scrotum, his pulse was 110
what is DD & how to differentiated ?

(10 Marks) دور ثانی

B. EXPLAIN

THE FOLLOWING STATEMENTS



1. Testicular tumors, the scrotum should be via an inguinal Approach

(2007 – دور اول – Kasr)

- To prevent opening of alternative way for lymphatic spread especially with **Seminoma**

2. Varicocele is more common of Lt. side.

(2006 – دور اول – 6. oct.)

- Because of
 - ① Lt. Testicular vein **opens** in the Lt. Renal vein at Rt. angle i.e. **No** protective valves.
 - ② Lt. Testicular vein **lies** beneath the Sigmoid colon and so liable to compression.
 - ③ Lt. Testicular vein **be longer** because the Lt. Testis usually lies at lower level than Rt. Testis
 - ④ Lt. Renal vein **pass** anterior to aorta & posterior to superior mesenteric artery i.e. **Nut Cracker**

C. CASES



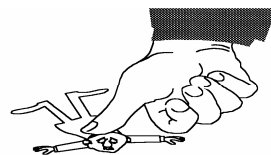

Case [87] [Torsion Testicle from Acute Epididymo-orchitis]

Adolescent boy, came to emergency room, complaining of severe pain in the scrotum, his pulse was 110

(Kasr - دور ثانی - 2009)

- What is DD & how to differentiated ?

بسم الله
GOOD LUCK

Dr. WAEL METWALY